





How I do medial approach for Valgus knee

Ali Al Belooshi

MB Bch LRCPSI FRCSC MBA

Orthopedic Consultant

A. Professor MBRU & UAEU

Dubai UAE







Indication for medial paralpatella approach

- All valgus knee except:
- 1. Severe Valgus deformity > 20 degree not reducible
- 2. Lateral patella subluxation

Case

- 65 years old Female
- RA on biologic medications
- Exhausted all non operative Rx modalities

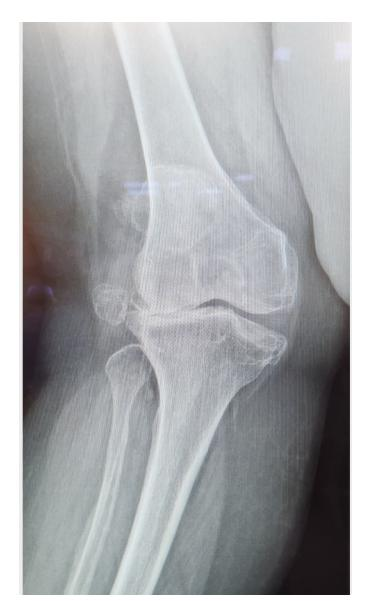

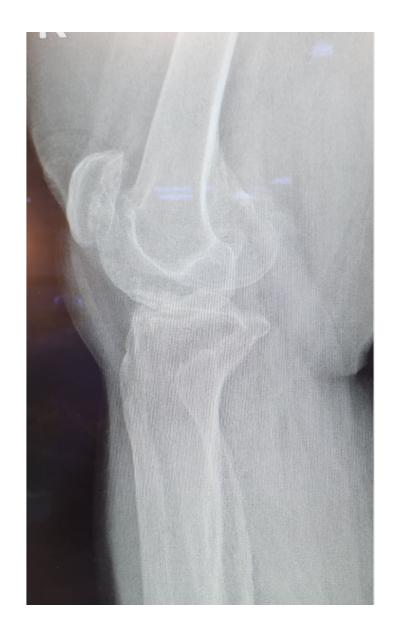

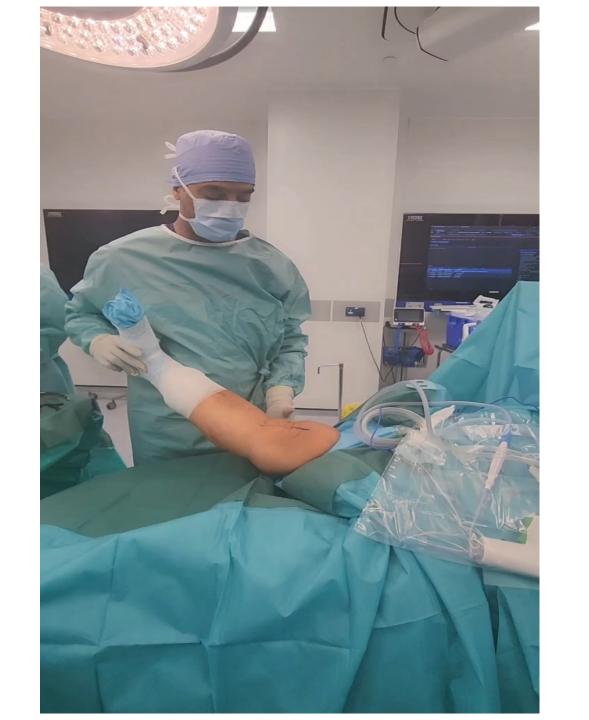

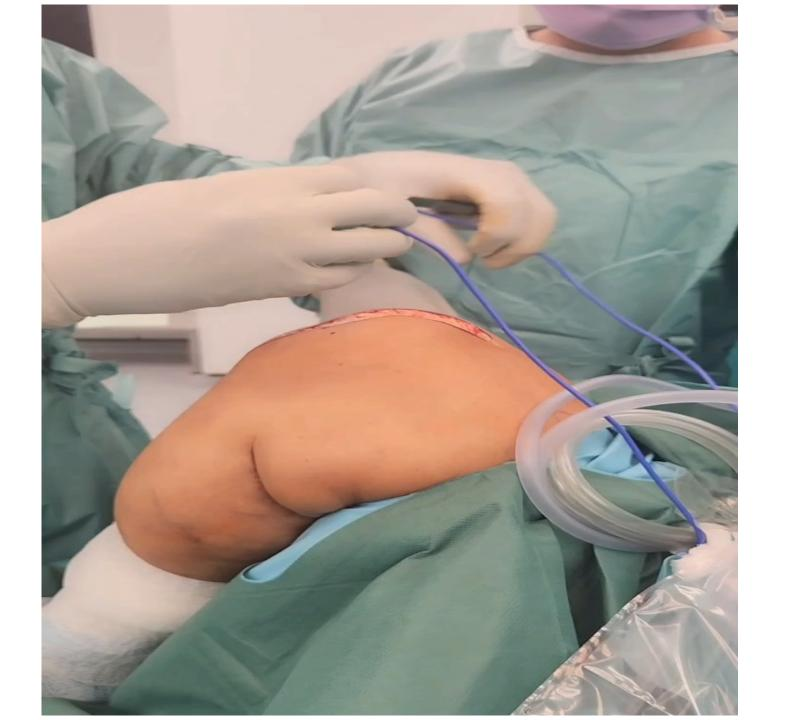

Don't forget to do lateral releases if required

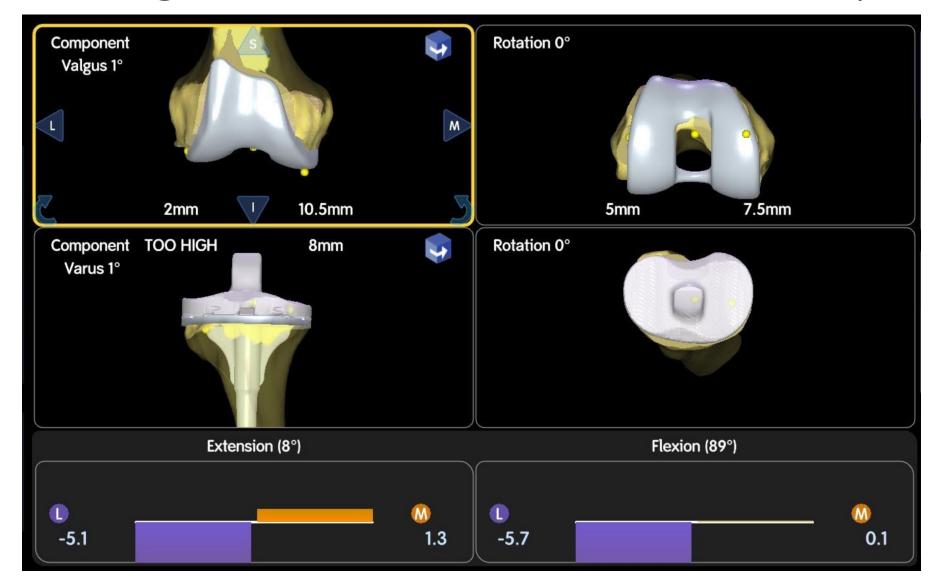

Post Op Images

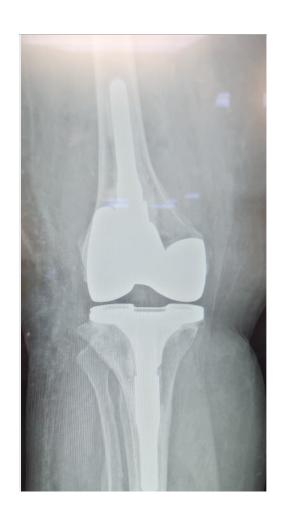

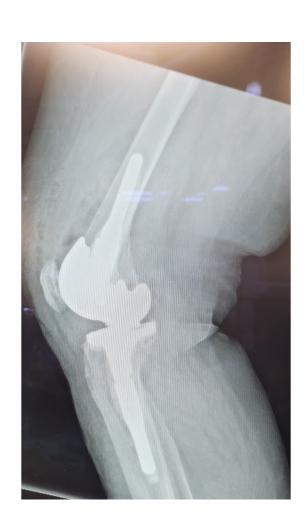

Why I use medial parapatella approach for most valgus knees

- Familiar approach in not common cases
- Very easy to access entire tibia without risk of injury MCL
- Soft tissue release are done from medial side are straight forward
- Lateral patella release often not needed if components rotation done well